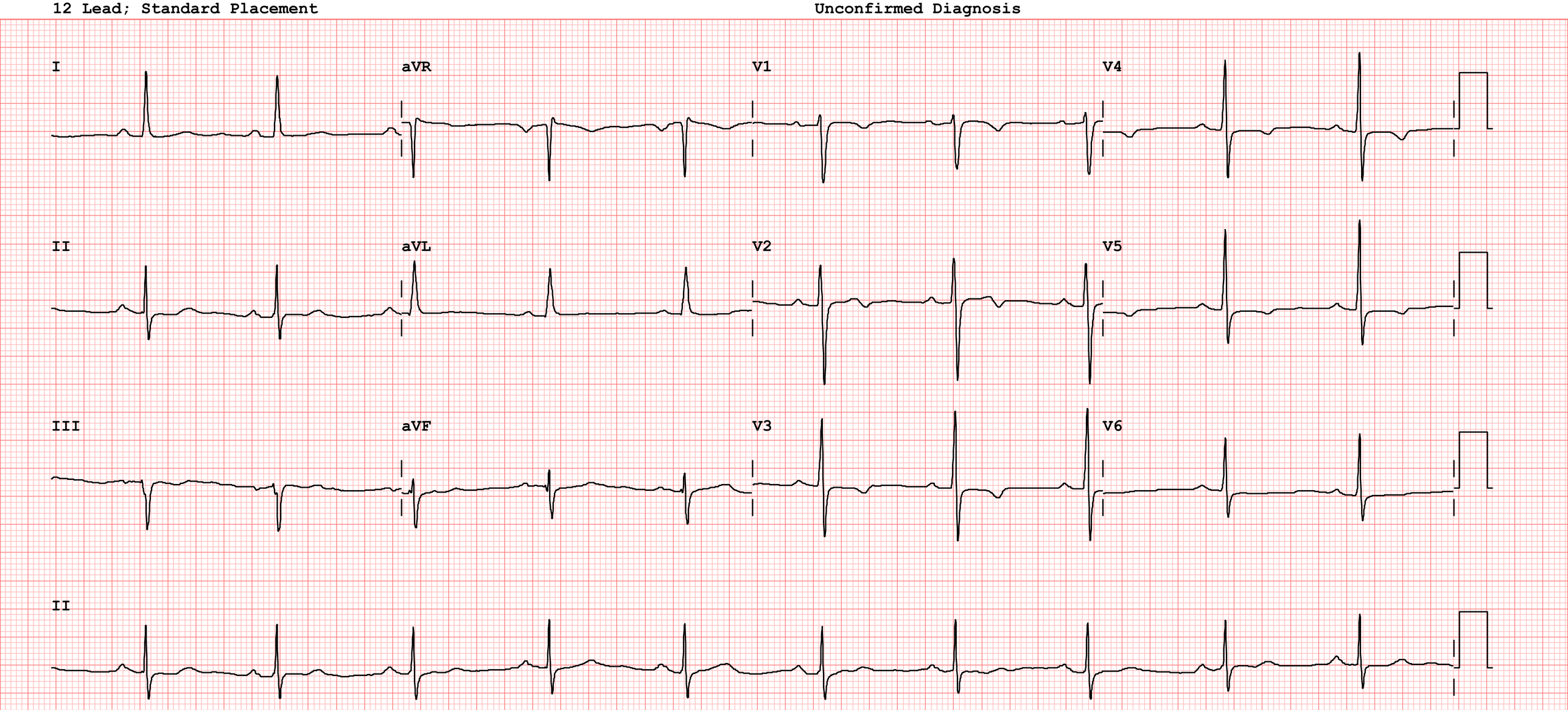
SUMERA 18/06/2022 13:33:34

42 Years Female SRINIVASA HEART CENTRE,HNK,WGL.

Rate	62	. SINUS RHYTHM.....normal P axis, V-rate 50- 99
RR	968	. BORDERLINE LEFT AXIS DEVIATION.....QRS axis (-15,-29)
PR	187	. NONSPECIFIC T ABNRM, ANTEROLATERAL LEADS.....T <-0.10mV, I aVL V2-V6
QRSD	99	
QT	406	
QTcB	413	
QTcF	410	
--AXIS--		
P	24	
QRS	-21	
T	51	

- ABNORMAL ECG -

12 Lead; Standard Placement Unconfirmed Diagnosis



Device: Speed: 25 mm/sec Limb: 10 mm/mV Chest: 10.0 mm/mV F 60~ 0.15-150 Hz 100B CL P?